

# Concomitant presence of *JAK2V617F* mutation and *BCR-ABL* translocation in two patients: A new entity or a variant of myeloproliferative neoplasms (Case report)

FILIPA MOUSINHO<sup>1\*</sup>, ANA P. AZEVEDO<sup>2-4\*</sup>, TATIANA MENDES<sup>1</sup>,  
PAULA SOUSA E SANTOS<sup>1</sup>, RITA CERQUEIRA<sup>5</sup>, SÓNIA MATOS<sup>6</sup>, SÓNIA SANTOS<sup>6</sup>,  
SÂNCIA RAMOS<sup>7</sup>, JOÃO FARO VIANA<sup>2</sup> and FERNANDO LIMA<sup>1</sup>

Departments of <sup>1</sup>Clinical Hematology and <sup>2</sup>Clinical Pathology, Hospital of São Francisco Xavier, West Lisbon Hospital Centre, 1449-005 Lisbon; <sup>3</sup>Centre for Toxicogenomics and Human Health (ToxOmics), Genetics, Oncology and Human Toxicology, NOVA Medical School/Faculty of Medical Sciences, NOVA University of Lisbon, 1169-056 Lisbon; <sup>4</sup>Superior Institute of Health Sciences Egas Moniz, 2829-511 Monte da Caparica; <sup>5</sup>CGC Clinical Genetics Centre, 4000-432 Porto; <sup>6</sup>GenoMed-Molecular Medicine Diagnosis, Molecular Medicine Institute, Faculty of Medicine University of Lisbon, 1649-028 Lisbon; <sup>7</sup>Pathology Department, Hospital of São Francisco Xavier, West Lisbon Hospital Centre, 1449-005 Lisbon, Portugal

Received November 7, 2017; Accepted February 22, 2018

DOI: 10.3892/mmr.2018.9032

**Abstract.** Myeloproliferative neoplasms (MPNs) are classically divided into BCR RhoGEF and GTPase activating protein (*BCR*)-*ABL* proto-oncogene 1 non-receptor tyrosine kinase (*ABL*) positive chronic myeloid leukemia (CML) and BCR-*ABL* negative MPNs, including essential thrombocythemia (ET). One of the major diagnostic criteria for ET is the absence of the philadelphia chromosome, thus when present it is almost indicative of CML. ET and CML are considered to be mutually exclusive; however, there are rare situations in which patients with ET present positive *BCR-ABL* without the features of CML. Although from the literature review, the frequency of *JAK2V617F* mutation and *BCR-ABL* translocation coexistence in MPNs is low, it may be higher than expected. The current study reported cases of two patients with an initial diagnosis of ET in the presence of *JAK2V617F* mutation and *BCR-ABL* translocation by fluorescent *in situ* hybridization. Both patients presented with a heterozygous *BCR-ABL* translocation, and absence of p190 and p210 transcripts, seemingly a der(9) in the background of an ET *JAK2V617F* mutation.

## Introduction

According to World Health Organization (WHO) 2008 Classification of tumours of haematopoietic and lymphoid tissues and 2016 revision, myeloproliferative neoplasms (MPNs) can be classified into two major groups, chronic myeloid leukemia (CML) and Philadelphia-negative MPNs (PN-MPNs), such as polycythemia vera (PV), essential thrombocythemia (ET) and primary myelofibrosis (PMF) (1). These disorders are more frequently found in elderly patients, mostly in men (1).

One of the major genetic insights into the pathogenesis of the PN-MPNs included the identification of the somatic point gain-of-function mutations in Janus kinase 2 gene (*JAK2*), leading to the activation of the JAK/STAT signaling pathway (signal transducer and activator of transcription), culminating in exacerbated cellular proliferation, resistance to apoptosis and evolution to MPNs (2-4). On the other hand, the identification of Philadelphia chromosome (Ph), a translocation involving chromosomes 9 and 22 that results in the formation of the *BCR-ABL* fusion gene, constitutes the defining leukemogenic event in CML (5,6). ET is characterized by a high platelet count, often associated with thrombotic and hemorrhagic events, and the presence of *JAK2* mutation in about 50-60% of cases (7-9).

As far as we know from literature revision, the frequency of concurrent presence of *JAK2V617F* mutation and *BCR-ABL* translocation in a single individual with a MPN is a rare event, independently of what phenotype expresses earlier, PN-MPN or CML (10-13).

Although ET and CML are considered to be mutually exclusive, rare cases of concomitant presence of *BCR-ABL* translocation positive CML and *JAK2V617F* mutation positive ET have been reported in the literature (10,13).

*Correspondence to:* Dr Ana P. Azevedo, Department of Clinical Pathology, Hospital of São Francisco Xavier, West Lisbon Hospital Centre, Estrada do Forte do Alto do Duque, 1449-005 Lisbon, Portugal  
E-mail: anpazevedo@gmail.com

\*Contributed equally

**Key words:** myeloproliferative neoplasms, essential thrombocythemia, chronic myeloid leukemia, *JAK2V617F* mutation, *BCR-ABL* translocation

We report here the case of two patients initially included in a data base population of 58 patients with the diagnosis of ET in the presence of *JAK2V617F* mutation, with the suspicion of coexistence with *BCR-ABL* translocation. Patient anonymity was guaranteed and consent was provided, in agreement with the Declaration of Helsinki. The Institutional Ethics Board of the Hospital of São Francisco Xavier, West Lisbon Hospital Centre (Lisbon, Portugal) approved the present study.

## Case report

**Case report 1.** A 75-year-old man with a medical history of dyslipidemia, hypertension, acute myocardial infarction, and ischemic stroke in August 2013. In December 2013 this patient was hospitalized with his second ischemic stroke. Although he had confirmed poor adherence to the prescribed therapy for cardiovascular risk patients, in January 2014 he was referred to the hematology consultation for maintained thrombocytosis and leukocytosis, since at least August 2013 (as there was no previous laboratory data available).

Evaluation revealed platelet count of  $1,405 \times 10^9/l$ , leukocytosis ( $15 \times 10^9/l$ ), with normal formula, and without immature precursor cells as well as normal hemoglobin (Table I).

Abdominal ultrasound confirmed absent splenomegaly and Bone marrow (BM) aspirate showed megakaryocytic hyperplasia and enlarged megakaryocytes, with no abnormalities of the myeloid and erythroid series (Fig. 1). BM biopsy showed a hypercellular marrow (80%), megakaryocytic and granulocytic (slight) hyperplasia (Fig. 2).

Molecular biology (Fig. 3) and cytogenetic tests were performed in peripheral blood and the results revealed positivity for the *JAK2V617F* mutation and a karyotype of 45,X,-Y[5]/46,XY[15]. The fluorescence *in situ* hybridization (FISH) was positive for the *BCR-ABL* translocation in 16% with an atypical pattern. The *BCR-ABL* transcript was not detected by the conventional reverse transcriptase-polymerase chain reaction (RT-PCR) method (specific for p190 and p210 transcripts). This high risk patient received a daily hydroxyurea (HU), and low dose aspirin regimen as secondary thrombotic prevention. A good response to treatment was achieved, with normalization of leukocytes and platelets reduction of greater than 50% after one month and normalization of platelets after five months of therapy (Table I). This patient had very poor compliance to the therapy and hospital check-ups, so tyrosine kinase inhibitor (TKI) that was planned to be introduced, was never started since the patient did not come to collect the medication at the hospital. His clinical and laboratory situation has worsened and the patient died by the beginning of 2017, from infectious complications.

**Case report 2.** A 76 years old man, with previous history of cardiovascular risk factors, namely Diabetes mellitus, dyslipidemia and Ischemic cardiomyopathy submitted to cardiac bypass due to myocardial infarction in 2001.

Presented with isolated thrombocytosis ( $1,022 \times 10^9/l$ ) in 2005, which led the patient to the Hematology Department to study the etiology behind the maintained increased level of platelet count (Table II).

In a patient with previous history of thrombotic event, it was imperative to understand the etiology of such abnormal

changes in blood analysis, since it might have been in close relation to the previous cardiac event described.

At this time, high platelet count was asymptomatic, and there was neither clinical nor analytical blood data for detecting an associated inflammatory process or any recent surgeries explaining this finding.

Abdominal ultrasound showed normal spleen morphology, and there were no Howell-Jolly bodies nor pitted erythrocytes found in blood smear analysis, that could be interpreted as reactive thrombocytosis due to functional hyposplenism.

Blood sideremia and iron stores were between normal ranges, and no history of hemorrhage was present. Excluded secondary causes of thrombocytosis and based on an indolent clinical course, a primary cause was admitted. The MPNs are the most common responsible entities and so cytogenetics and molecular biology tests on *JAK2V617F* mutation and *BCR-ABL* t(9;22) were performed in peripheral blood. *JAK2V617F* was positive and, once again, the FISH test was positive for the *BCR-ABL* translocation in 17% with an atypical pattern (Fig. 4), but *BCR-ABL* transcript was not detected by the RT-PCR method. No metaphases were observed in the karyotype for evaluation. Having this data discussed, and taking into account the presence of these mutations, the diagnosis of ET *JAK2V617F* and *BCR-ABL* positive was admitted. The patient started on HU 500 mg (alternate day progressing to 1 g/alternate day) and TKI (Imatinib, 400 mg/day). A few months later, TKI was suspended and the patient remained under treatment with HU, actually with well controlled disease.

Regarding the methodology used for genetic study, extraction of whole DNA from peripheral blood was accomplished by cell lysis followed by ethanol precipitation and recovery of the DNA by elution in a buffer solution (QIAamp® DNA Mini kit; Qiagen GmbH, Hilden, Germany). The presence/absence of *JAK2V617F* mutation was determined by amplification refractory mutation system (ARMS)-PCR (in-house), based on amplification of a genomic fragment which includes the region corresponding to amino acid 617 of the JAK2 protein, and on the differential detection on agarose gel of the normal or mutated alleles through the use of allele-specific primers. The test result is qualitative and the test sensitivity is 1%. Quantification of *JAK2* was obtained by high resolution melting PCR (HRM-PCR) (LightCycler® 480 Instrument; Roche Molecular Diagnostics, Pleasanton, CA, USA), with a sensitivity of about 10% of mutated cells. Conventional RT-PCR was performed for the identification of *BCR-ABL* transcripts (specific for p190 and p210), after RNA extraction, according to the methodology described by van Dongen *et al.* (14). Results are analyzed on agarose gel electrophoresis. FISH analysis was done on 100 nuclei after hybridization with specific probes for t(9;22) *BCR-ABL* (Vysis LSI *BCR-ABL* Dual Color, Dual Fusion Translocation Probe).

## Discussion

Several authors have investigated the relationship between *JAK2V617F* and *BCR-ABL* anomalies and many theories have been postulated in the last years, especially after the identification of *JAK2V617F* mutation in 2005.

Table I. Results over time and therapy prescribed for case study 1.

Characteristic	Time point					
	2014				2016	2017
	January	February	June	September	August	January
Platelets ( $\times 10^9/l$ )	1,405	698	375	547	199	1,596
Hemoglobin (g/dl)	14.3	13.4	12.3	12.8	13.9	7.9
Leucocytes ( $\times 10^9/l$ )	15.1	6.9	6.2	6.3	3.9	18.9
<i>JAK2V617F</i> mutation	Positive (25%)	-	-		Positive	-
<i>BCR/ABL</i> t(9;22) (FISH)	Positive 16% (atypical pattern)	-	-	Positive 21% (atypical pattern)	-	-

Hydroxyurea and aspirin were given from January 2014 onwards. Due to maintained thrombocytosis and leukocytosis, and thrombotic previous history, patients received a daily hydroxyurea and low dose aspirin therapeutic regimen. *BCR/ABL*, BCR RhoGEF and GTPase activating protein-ABL proto-oncogene 1 non-receptor tyrosine kinase; FISH, fluorescent *in situ* hybridization.

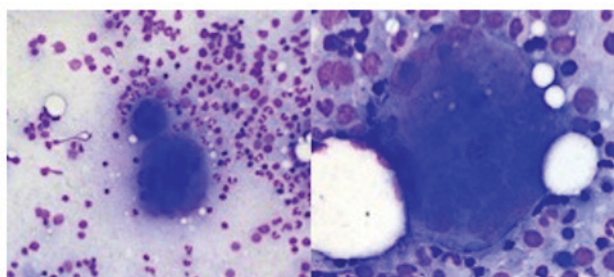

Figure 1. Case study 1: Bone marrow aspirate showed megakaryocytic hyperplasia and enlarged megakaryocytes, with no abnormalities of the myeloid and erythroid series (May-Grünwald-Giemsa stain, x40 and x100).

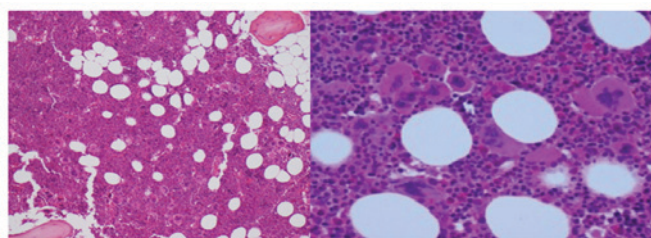

Figure 2. Case study 1: Bone marrow biopsy showed a hypercellular marrow (80%), megakaryocytic and granulocytic hyperplasia (hematoxylin and eosin staining, x40 and x100).

The Janus kinase 2 gene (*JAK2*; cytogenetic location: 9p24.1) provides instructions for making a protein that promotes the growth and division (proliferation) of cells. This protein is part of a signaling pathway called the JAK/STAT pathway, which transmits chemical signals from outside the cell to the cell's nucleus. The *JAK2* protein is especially important for controlling the production of blood cells from hematopoietic stem cells. These stem cells are located within the bone marrow and have the potential to develop into red blood cells, white blood cells, and platelets.

The Philadelphia chromosome (chromosome 22) results from the reciprocal translocation of genetic material between chromosome 9 and chromosome 22, and contains the fusion gene

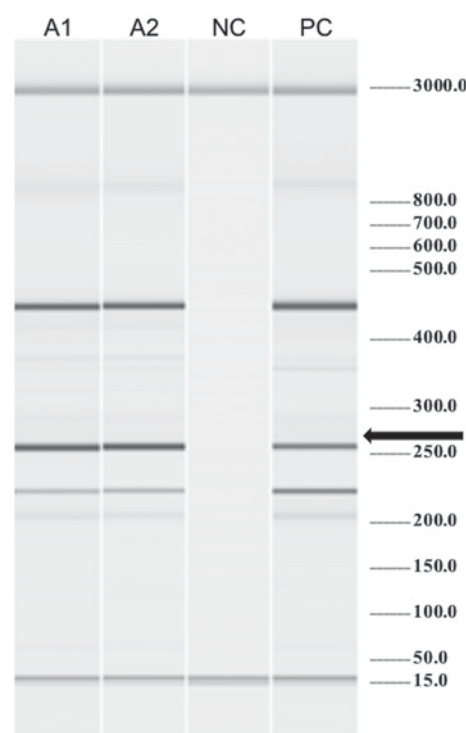

Figure 3. Case study 1: Molecular biology test revealed positivity for the *JAK2V617F* mutation (black arrow) in peripheral blood (A1 and A2, patient; CN, negative control; CP, positive control).

*BCR-ABL*, which codes for a tyrosine kinase signaling protein that causes the cells to divide uncontrollably (particularly CML cells).

From 2007 to 2015, at least 42 patients with this double mutated phenotype were reported in the literature (10,12,15,16). Moreover, the Italian group of Pieri *et al* (17) studied 314 patients with CML and identified 8 cases (2.55%) with concomitant *JAK2V617F* mutation. Pagnano *et al* detected only one case with *JAK2V617F* mutation among 55 cases of CML analyzed (13).

Among these different studies reported, several patterns were described: i) Initially diagnosed with CML and treated

Table II. Results over time and therapy prescribed for case study 2.

Characteristic	Time point					
	2005	2009	2013	2016	2017	
	March	March	September	February	January	August
Platelets (x10 <sup>9</sup> /l)	1022	478	684	909	413	252
Hemoglobin (g/dl)	14.6	14.7	12.2	13.1	14.1	11.8
Leucocytes (x10 <sup>9</sup> /l)	9.4	6.9	22.4	30.1	38.4	7.3
JAK2V617F mutation	-	-	-	-	Positive	-
BCR/ABL t(9;22) (FISH)	-	-	-	-	Positive 17% (atypical pattern)	-

The patient was started on HU for thrombocytosis, with subsequent increase in dose and the addition of TKI. A few months later, TKI was suspended and HU treatment was maintained. *BCR/ABL*, BCR RhoGEF and GTPase activating protein-ABL proto-oncogene 1 non-receptor tyrosine kinase; FISH, fluorescent *in situ* hybridization; HU, hydroxyurea; TKI, tyrosine kinase inhibitor.

Figure 4. Case study 2: FISH test. It revealed positivity for the the BCR-ABL translocation with an atypical pattern, in which a unique fusion signal is detected. BCR/ABL, BCR RhoGEF and GTPase activating protein-ABL proto-oncogene 1 non-receptor tyrosine kinase; FISH, fluorescent *in situ* hybridization

with imatinib that proceeded to a *JAK2V617F* myeloproliferative phenotype; ii) initially diagnosed with CML coexisting with *JAK2V617F* mutation positive PV, ET or PMF; or iii) initially diagnosed with *JAK2V617F* mutation positive PN-MPN, ET more rarely, evolving years later to CML (10). Commonly, men above 50 years old were the most frequently affected (10).

A question still has to be clarified: Which is the first anomaly to occur? Several working groups reported that in some cases of PN-MPNs that evolved to CML, *JAK2V617F* mutation was the first leukemogenic event and BCR-ABL the second positive clone (10). Moreover, it was also speculated that *JAK2V617F* mutations are present in hematopoietic stem cells, with an additional BCR-ABL translocation being subsequently acquired in a sub-clone (10,18). However, other groups didn't confirm these results, and postulate that the two anomalies are present since the beginning of the process (10). Indeed, about the amount of cellular clones involved, there are reports that state that two different clones are involved, with the phenotypic expression depending on which one of the aberrations is 'dominating', as a result of therapy targeted to the other anomaly (10,11,19,20). On the other hand, there are some authors evidencing that all the myeloid cells bear *JAK2V617F* mutation, including granulocytic and erythroid colonies, while BCR-ABL translocation is confined to a small compartment

of myeloid progenitor cells, only in granulocytic colonies (10). In contrast, other reports showed the simultaneous presence of both BCR-ABL transcript and *JAK2V617F* mutation in the majority of granulocytic and erythroid colonies at the time CML diagnosis was established, corroborating the hypothesis that only one cellular clone is bearing concomitantly the two anomalies (10,11).

Therefore, the phenotypic heterogeneity can be the result of the expression of a pre-existing mutated clone previously 'silent' or of the accumulation of several genetic events conferring genetic instability and leading to a 'new' anomaly (12).

As far as we know from literature revision, there are no other reports of positivity for *JAK2* mutations, other than V617F, with the concomitant presence of BCR-ABL translocation.

One of the diagnostic criteria for ET, is the absence of the Ph chromosome. BCR-ABL positive ET without features of CML in blood and bone marrow is a rare entity and constitute less than 5% of ET diagnosis. Some authors have proposed to consider those cases as CML associated with a rather poor prognosis because of the high tendency to progress to myelofibrosis and blastic transformation after a few to several years (16,20,21).

An important difference between BCR-ABL positive ET and BCR-ABL positive CML at time of presentation is the absence of splenomegaly in the first situation (16).

The bone marrow in BCR-ABL positive ET is featured by predominant smaller than normal and hypo/mononucleated megakaryocytes caused by BCR-ABL gene and protein induced maturation defect of the hematopoietic stem cells. This contrasts with clustered enlarged megakaryocytes in BCR-ABL negative ET due to growth advantage and proliferation of constitutively activated *JAK2* or *MPL* somatic mutated megakaryocytes (16).

The first patient reported had diagnostic features that matched CML and ET. However, his overall clinical presentation including bone marrow features was more commonly suggestive of ET. Since the t(9;22) was positive in FISH, according to the results, there should have been found a positive result in molecular biology tests as well. Moreover, no Ph



chromosome was detected by karyotype. The second patient reported was more suggestive of ET and did not have typical clinical, nor morphologic findings for CML. The t(9;22) was also positive only by FISH, with a negative result in molecular biology tests. In this case it was not possible to evaluate karyotype due to metaphases absence.

In both patients, search for *JAK2V617F* mutation and *BCR-ABL* was concomitant, making very difficult to know if both mutations were present from the beginning or the order of appearance of each one of them. The fact that the study has been performed before therapy institution, excludes the possible inhibitory effect of it over one of the altered clones, making the other more expressive.

Given the above, several questions have to be raised: Are these genomic alterations found in these two patients and their atypical pattern really true and clinically significant or are they false positive results? May those be new/distinct clinical entities? Should we consider Ph positive ET as distinct entity, separate from Ph negative ET and Ph positive CML?

As mentioned above, studies describing cases initially diagnosed with *JAK2V617F* mutation positive PN-MPN, evolving later to CML, were rarely ET patients (10), in contrast to our report.

Although, the concomitant presence of these two anomalies in these patients didn't seemed to exclude the diagnosis of ET, at diagnosis or in some point of their clinical course, both patients evidenced a distinct clinical (thrombocytosis with associated leukocytosis) or morpho-histological (megakaryocytic) phenotype from what was expected for ET with isolated *JAK2V617F* positive or Ph positive CML, but apparently not influencing the course of the disease.

Both patients showed an atypical pattern for *BCR-ABL* translocation search by FISH, said to be atypical because only one fusion signal was observed, instead of the two signals expected, with a percentage of *BCR-ABL* translocation of approximately 20%. RT-PCR was performed using only a single primer pair, failing the identification of p190 and p210 transcripts of *BCR-ABL* fusion gene, and making the presence of *BCR-ABL* tyrosine kinase activity questionable. Real time PCR was a distinct possible technique to be used for the identification and quantification of *BCR-ABL* p210 (mainly b3a2 and b2a2 types) transcripts, however it was not performed.

Since no *BCR-ABL* transcripts were detected by RT-PCR, one hypothesis is that the unique fusion signal detected by FISH could correspond only to der(9), and not to Ph chromosome with associated tyrosine kinase activity (on chromosome 22). Confirmation could be achieved doing FISH in metaphases, which was only possible in the first case, since the second patient had no metaphases to allow it. This way, we were not able to be sure of the localization of break points and consequent fusion.

On the other hand, a missense on the primer site or the probe pairing region could also explain such RT-PCR result, but there is a vast experience with the used primers, internationally designed and certified.

Regarding clarification of the possible mechanism of association of *JAK2V617F* mutation and a 'true' *BCR-ABL* translocation involved in our patients, it would be useful to analyze *JAK2V617F* mutation and *BCR-ABL* gene in each colony of BFU-E or CFU-C.

Given the above, probably these cases correspond to two patients with a variant ET, in which we possibly can hypothesize that the presence of der(9) chromosome might be involved in those phenotypic differences. As far as we are aware, no other studies describing these two 'truly' genomic alterations have found a *BCR-ABL* aberrant pattern similar to our cases. However, Larsen *et al* (22). Described the case of four patients *JAK2V617F* positive with associated distinct karyotypic aberrations [including der(9;18)], presenting with a distinct clinical and prognostic profile. Likewise, another study also reported the association of der(9) chromosome and acute lymphoblastic leukemia (23), with prognostic impact.

Moreover, WHO does not currently address the classification of MPNs that have more than one genetic abnormality, but it is well established that the presence of additional co-operating mutations in myeloid genes (along with other important risk factors) has a straight relationship with phenotype and clinical outcome definition (24,25). Cytogenetic analysis allows to identify subgroups of patients with a distinct phenotype and prognostic profile, and should be performed in conjunction with *JAK2* mutation analysis PN-MPNs patients (22).

Furthermore, the concomitant presence of two molecular markers is well defined for certain diseases, and raises several issues, including the best therapeutic strategy to adopt. But, therapeutic decisions should not be based only on molecular biology test results (18).

CML can express on the background of a *JAK2V617F* positive PN-MPN, and treatment with TKI might reveal/make more expressive the PN-phenotype. It is of great importance to recognize and investigate the association of both anomalies, especially in CML patients who have an unusual clinical/laboratorial course, with hemoglobin and/or platelets count increase, or when they do not respond to therapy, making the diagnosis of other MPNs to have practical therapeutic consequences.

It seems that for these complex patients the most efficient therapeutic choice is to associate a TKI with a *JAK2* inhibitor (10,11).

## Acknowledgements

Not applicable.

## Funding

No funding was received.

## Availability of data and materials

All data generated or analyzed during this study are included in this published article.

## Authors' contributions

FM and APA contributed to the conception and design of the work, acquisition, analysis and interpretation of data; drafted and wrote the manuscript, revising it critically for important intellectual content; were accountable for all aspects of the work in ensuring that questions related to the accuracy and integrity of any part of the work were appropriately investigated

and resolved. TM, PSS, RC, SM, SS, JFV and FL analyzed the data and revised the paper. SR provided the histological images and revised the paper. All authors approved the final manuscript.

### Ethics approval and consent to participate

Patient anonymity and consent was guaranteed, in agreement with the Declaration of Helsinki. the Institutional Ethic Board of Hospital of São Francisco Xavier, West Lisbon Hospital Centre (ref. no. 120/CE\_2009) approved this study.

### Consent for publication

Patient anonymity and consent was guaranteed, in agreement with the Declaration of Helsinki.

### Competing interests

The authors declare that they have no competing interests.

### References

- Arber DA, Orazi A, Hasserjian R, Thiele J, Borowitz MJ, Le Beau MM, Bloomfield CD, Cazzola M and Vardiman JW: The 2016 revision to the World Health Organization classification of myeloid neoplasms and acute leukemia. *Blood* 127: 2391-2405, 2016.
- Kralovics R, Passamonti F, Buser AS, Teo SS, Tiedt R, Passweg JR, Tichelli A, Cazzola M and Skoda RC: A gain-of-function mutation of JAK2 in myeloproliferative disorders. *N Engl J Med* 352: 1779-1790, 2005.
- Levine RL, Wadleigh M, Cools J, Ebert BL, Wernig G, Huntly BJ, Boggon TJ, Wlodarska I, Clark JJ, Moore S, *et al*: Activating mutation in the tyrosine kinase JAK2 in polycythemia vera, essential thrombocythemia, and myeloid metaplasia with myelofibrosis. *Cancer Cell* 7: 387-397, 2005.
- Baxter EJ, Scott LM, Campbell PJ, East C, Fourouclas N, Swanton S, Vassiliou GS, Bench AJ, Boyd EM, Curtin N, *et al*: Acquired mutation of the tyrosine kinase JAK2 in human myeloproliferative disorders. *Lancet* 365: 1054-1061, 2005.
- Nowell PC: The minute chromosome (Phl) in chronic granulocytic leukemia. *Blut* 8: 65-66, 1962.
- Rowley JD: Letter: A new consistent chromosomal abnormality in chronic myelogenous leukaemia identified by quinacrine fluorescence and Giemsa staining. *Nature* 243: 290-293, 1973.
- Tefferi A and Pardanani A: Myeloproliferative, neoplasms: A contemporary review. *JAMA Oncol* 1: 97-105, 2015.
- Levine RL: Mechanisms of mutations in myeloproliferative neoplasms. *Best Pract Res Clin Haematol* 22: 489-494, 2009.
- Hinds DA, Barnholt KE, Mesa RA, Kiefer AK, Do CB, Eriksson N, Mountain JL, Francke U, Tung JY, Nguyen HM, *et al*: Germ line variants predispose to both JAK2 V617F clonal hematopoiesis and myeloproliferative neoplasms. *Blood* 128: 1121-1128, 2016.
- Qin YW, Yang YN, Li S and Wang C: Coexistence of JAK2V617F mutation and BCR-ABL translocation in a pregnant woman with essential thrombocythemia. *Indian J Hematol Blood Transfus* 30 (Suppl 1): S331-S334, 2014.
- Zhou A, Knoche EM, Engle EK, Fisher DA and Oh ST: Concomitant JAK2 V617F-positive polycythemia vera and BCR-ABL-positive chronic myelogenous leukemia treated with ruxolitinib and dasatinib. *Blood Cancer J* 5: e351, 2015.
- Ursuleac I, Colita A, Adam T, Jordan C, Ilea A and Coriu D: The concomitant occurrence of JAK2V617F mutation and BCR/ABL transcript with phenotypic expression-an overlapping myeloproliferative disorder or two distinct diseases? -case report. *J Med Life* 6: 34-37, 2013.
- Pagnano KB, Delamain MT, Magnus MM, Vassallo J, DE Souza CA, DE Almeida D and Lorand-Metze I: Concomitant essential thrombocythemia with JAK2 V617F mutation in a patient with chronic myeloid leukemia with major molecular response with imatinib and long-term follow-up. *Oncol Lett* 12: 485-487, 2016.
- van Dongen JJ, Macintyre EA, Gabert JA, Delabesse E, Rossi V, Saglio G, Gottardi E, Rambaldi A, Dotti G, Griesinger F, *et al*: Standardized RT-PCR analysis of fusion gene transcripts from chromosome aberrations in acute leukemia for detection of minimal residual disease. Report of the BIOMED-1 concerted action: Investigation of minimal residual disease in acute leukemia. *Leukemia* 13: 1901-1928, 1999.
- Hummel JM, Kletecka MC, Sanks JK, Chiselite MD, Roulston D, Smith LB, Czuchlewski DR, Elenitoba-Johnson KS and Lim MS: Concomitant BCR-ABL1 translocation and JAK2(V617F) mutation in three patients with myeloproliferative neoplasms. *Diagn Mol Pathol* 21: 176-183, 2012.
- Michiels JJ, Ten Kate FWJ, De Raeve H and Gadisseur A: Bone marrow features and natural history of BCR/ABL-positive thrombocythemia and chronic myeloid leukemia compared to BCR/ABL-negative thrombocythemia in essential thrombocythemia and polycythemia vera. *J Hematol Thromboembolic Dis* 3, 2015.
- Pieri L, Spolverini A, Scappini B, Occhini U, Birtolo S, Bosi A, Albano F, Fava C and Vannucchi AM: Concomitant occurrence of BCR-ABL and JAK2V617F mutation. *Blood* 118: 3445-3446, 2011.
- Heller P, Kornblihtt LI, Cuellar MT, Larripa I, Najfeld V and Molinas FC: BCR-ABL transcripts may be detected in essential thrombocythemia but lack clinical significance. *Blood* 98: 1990, 2001.
- Bee PC, Gan GG, Nadarajan VS, Latiff NA and Menaka N: A man with concomitant polycythemia vera and chronic myeloid leukemia: The dynamics of the two disorders. *Int J Hematol* 91: 136-139, 2010.
- Kwong YL, Chiu EK, Liang RH, Chan V and Chan TK: Essential thrombocythemia with BCR/ABL rearrangement. *Cancer Genet Cytogenet* 89: 74-76, 1996.
- LeBrun DP, Pinkerton PH, Sheridan BL, Chen-Lai J, Dubé ID and Poldre PA: Essential thrombocythemia with the Philadelphia chromosome and BCR-ABL gene rearrangement. An entity distinct from chronic myeloid leukemia and Philadelphia chromosome-negative essential thrombocythemia. *Cancer Genet Cytogenet* 54: 21-25, 1991.
- Larsen TS, Hasselbalch HC, Pallisgaard N and Kerndrup GB: A der(18)t(9;18)(p13;p11) and a der(9;18)(p10;q10) in polycythemia vera associated with a hyperproliferative phenotype in transformation to postpolycythemic myelofibrosis. *Cancer Genet Cytogenet* 172: 107-112, 2007.
- Specchia G, Albano F, Anelli L, Storlazzi CT, Zagaria A, Mancini M, Cuneo A, Pane F, Foà R, Manolelli F, *et al*: Deletions on der(9) chromosome in adult Ph-positive acute lymphoblastic leukemia occur with a frequency similar to that observed in chronic myeloid leukemia. *Leukemia* 17: 528-531, 2003.
- Rumi E and Cazzola M: Diagnosis, risk stratification, and response evaluation in classical myeloproliferative neoplasms. *Blood* 129: 680-692, 2017.
- Tefferi A: Myeloproliferative neoplasms: A decade of discoveries and treatment advances. *Am J Hematol* 91: 50-58, 2016.