

Rare presentation of a right retroperitoneal accessory spleen: A case report

JIAN-SONG ZHOU^{1*}, HAI-PING HU^{2*}, YUAN-YUAN CHEN³ and JIAN-DI YU²

¹Department of Gynecologic Oncology, Zhejiang Cancer Hospital, Hangzhou, Zhejiang 310062; ²Department of Urology, Zhejiang Hospital, Hangzhou, Zhejiang 310013; ³Department of Radiation Oncology, Hangzhou Cancer Hospital, Hangzhou, Zhejiang 310002, P.R. China

Received August 31, 2014; Accepted May 26, 2015

DOI: 10.3892/ol.2015.3622

Abstract. An accessory spleen is a congenital malformation, which is defined as ectopic splenic parenchyma. Here, an extremely rare case of a right retroperitoneal accessory spleen, mimicking a retroperitoneal neoplasm, is reported. A 40-year-old woman was referred following the incidental detection of a retroperitoneal neoplasm. Computed tomography and magnetic resonance imaging scans confirmed the presence of a retroperitoneal neoplasm at the hepatorenal recess. Retroperitoneoscopic excision was conducted, with excellent results. Pathological examination of the resected specimen revealed splenic tissue. In conjunction with a review of the literature and a discussion of the salient radiological features, the present case highlights the requirement for accurate preoperative diagnosis of an accessory spleen in the right retroperitoneal space, in order to avoid unnecessary surgical intervention.

Introduction

An accessory spleen is a congenital defect, defined as ectopic splenic parenchyma separated from the main body of the spleen. Although the majority are benign and do not usually require treatment, they may be mistaken for enlarged lymph nodes or neoplasms. Primary retroperitoneal neoplasms are a group of rare but diverse neoplasms that arise within the retroperitoneal space, which account for 0.1-0.2% of all malignancies in the body. Notably, 80-90% of all primary retroperitoneal tumors are malignant (1,2). Primary retroperitoneal neoplasms are classified as solid or cystic masses. Solid neoplasms are divided into three main categories according to the tissue of origin:

Correspondence to: Dr Jian-Di Yu, Department of Urology, Zhejiang Hospital, Building 1, 12 Lingyin Road, Hangzhou, Zhejiang 310013, P.R. China E-mail: yujd.pn@yeah.net

*Contributed equally

Key words: accessory spleen, retroperitoneal, ectopic

Mesodermal tumors, neurogenic tumors and extragonadal germ cell tumors (3). Computed tomography (CT) and magnetic resonance imaging (MRI) are essential for the characterization of primary retroperitoneal neoplasms, evaluating the extent of local invasion, identification of metastases, and determination of the optimal treatment response for such neoplasms (4). Therefore accurate preoperative diagnosis is important in order to avoid unnecessary surgical intervention. The current report discusses the case of a patient with a right retroperitoneal accessory spleen, mimicking a retroperitoneal neoplasm. Written informed consent was obtained from the patient's family.

Case report

A 40-year-old woman without any abdominal discomfort was referred to Zhejiang Hospital (Zhejiang, China) for surgical excision, following the incidental detection by B ultrasound of a right retroperitoneal neoplasm at Zhejiang Hospital. Routine physical examination and laboratory data, including full blood count, blood glucose, C-reactive protein, tumor markers and liver function tests, were all unremarkable. Her medical history was notable for a splenectomy performed in 2002, for splenic rupture as a result of upper abdominal trauma.

Ultrasonography demonstrated a space-occupying neoplasm, with a less abundant vascular supply than the surrounding normal tissue, located in the right retroperitoneal space (Fig. 1). CT imaging revealed a well-marginated ovoid neoplasm, of ~38.0x25.0 mm, in the right retroperitoneal space. An MRI scan further confirmed the presence of a neoplasm, with low signal intensity on T1-weighted images, high signal intensity on T2-weighted images and slightly enhanced signal intensity on the contrast-enhanced phases of dynamic MRI (Fig. 2). As a retroperitoneal neoplasm of unknown origin had been identified, a retroperitoneoscopic excision was conducted in order to remove the neoplasm with minimal invasiveness. Pathological examination of the resected specimen demonstrated splenic tissue (Fig. 3). The patient recovered well post-operatively.

Discussion

Primary retroperitoneal neoplasms are relatively rare. Malignant primary retroperitoneal neoplasms, which are more common than benign neoplasms in the retroperitoneal neoplasm, account

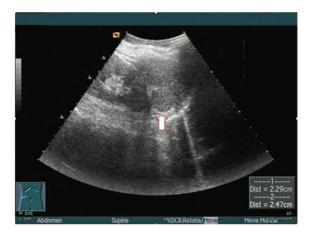

Figure 1. Ultrasonography demonstrated a space-occupying neoplasm (arrow), with a less abundant vascular supply than surrounding normal tissue, in the right retroperitoneal space.

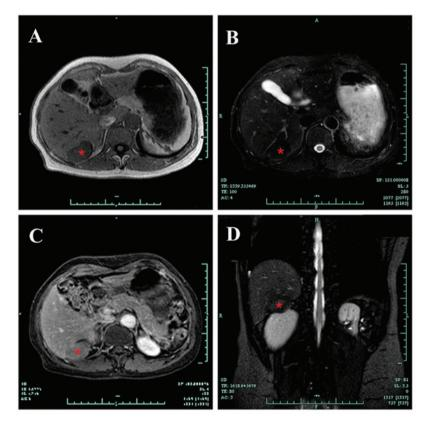

Figure 2. MRI confirmed the presence of a solid neoplasm (asterisk), with (A) low signal intensity on T1-weighted images and (B) high signal intensity on T2-weighted images. (C) The signal intensity of the neoplasm was slightly enhanced on the contrast-enhanced phases of dynamic MRI. (D) Coronal T2-weighted images.

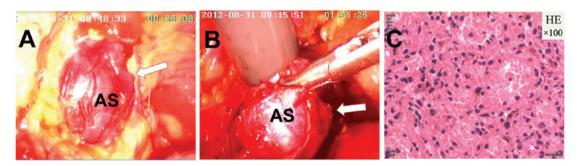

Figure 3. (A and B) Retroperitoneoscopic photograph demonstrating the accessory spleen (arrow). (C) Pathological examination of the resected specimen revealed splenic tissue (HE stain; magnification, x100). AS, accessory spleen; HE, hematoxylin and eosin.



for $\sim 0.1\%$ of all malignancies (5). When a retroperitoneal neoplasm of unknown origin is detected, surgical removal may be conducted and a definitive diagnosis may be made following pathological examination of the surgical specimen (2).

An accessory spleen is a common congenital defect that affects 10-30% of the population (6). They are generally small (15.0-20.0 mm) and are primarily located in the splenic hilum (75%) or in the tail of the pancreas (20%) (7). Occasionally they may be located in the splenorenal ligament, greater omentum, mesentery, presacral area, adnexal region, scrotum, pelvic cavity, liver or the thorax (8-12). Although an accessory spleen usually presents as an isolated asymptomatic abnormality, it may have clinical significance as it may be mistaken for an enlarged lymph node or a neoplasm. Therefore, the accurate preoperative diagnosis of an accessory spleen is important in order to avoid unnecessary surgery. CT/MRI and scintigraphy with Tc-99 m are helpful in marking the diagnosis of an accessory spleen (4).

In conclusion, the presence of an accessory spleen in the right retroperitoneal space is extremely rare (2). When a retroperitoneal neoplasm is detected, surgeons should be aware of the possibility of an accessory spleen in this location, in order to make precise preoperative diagnoses.

References

 Osman S, Lehnert BE, Elojeimy S, Cruite I, Mannelli L, Bhargava P and Moshiri M: A comprehensive review of the retroperitoneal anatomy, neoplasms, and pattern of disease spread. Curr Probl Diagn Radiol 42: 191-208, 2013.

- 2. Tambo M, Fujimoto K, Miyake M, Hoshiyama F, Matsushita C and Hirao Y: Clinicopathological review of 46 primary retroperitoneal tumors. Int J Urol 14: 785-788, 2007.
- 3. Shah JD, Kirshenbaum M and Shah KD: CT characteristics of primary retroperitoneal tumors and the importance of differentiation from secondary retroperitoneal tumors. Contemp Diagn Radiol 31: 1-5, 2008.
- Zhang C and Zhang XF: Accessory spleen in the greater omentum. Am J Surg 202: e28-e30, 2011.
- 5. Kim MK, Im CM, Oh SH, Kwon DD, Park K and Ryu SB: Unusual presentation of right-side accessory spleen mimicking a retroperitoneal tumor. Int J Urol 15: 739-740, 2008.
- Gardikis S, Pitiakoudis M, Sigalas I, Theocharous E and Simopoulos C: Infarction of an accessory spleen presenting as acute abdomen in a neonate. Eur J Pediatr Surg 15: 203-205, 2005.
- 7. Zhang KR and Jia HM: Symptomatic accessory spleen. Surgery 144: 476-477, 2008.
- 8. Cowles RA and Lazar EL: Symptomatic pelvic accessory spleen. Am J Surg 194: 225-226, 2007.
- Lee HJ, Kim YT, Kang CH and Kim JH: An accessory spleen misrecognized as an intrathoracic mass. Eur J Cardiothorac Surg 28: 640, 2005.
- Lhuaire M, Sommacale D, Piardi T, Grenier P, Diebold MD, Avisse C and Kianmanesh R: A rare cause of chronic abdominal pain: Recurrent sub-torsions of an accessory spleen. J Gastrointest Surg 17: 1893-1896, 2013.
- Rodriguez E, Netto G and Li QK: Intrapancreatic accessory spleen: A case report and review of literature. Diagn Cytopathol 41: 466-469, 2013.
- 12. Izzo L, Caputo M and Galati G: Intrahepatic accessory spleen: Imaging features. Liver Int 24: 216-217, 2004.